

Carcinoids and Capsules: A Case Series Highlighting the Utility of Capsule Endoscopy in Patients With Small Bowel Carcinoids

Michael G. Noujaim^{a, e, f}, Jonathan Green^{b, e}, May Min^c, Christopher R. Schlieve^b,
Krunal Patel^{c, d}, Mitchell Cahan^b, David Cave^{c, d}

Abstract

Background: Neuroendocrine tumors (NETs) or carcinoids arise at many different sites of the gastrointestinal tract. The small intestine is the most common site for NETs. Diagnosing small bowel carcinoids remains challenging given their non-specific presentations and the overall low incidence of small bowel tumors. Video capsule endoscopy (VCE) has significantly improved our ability to detect small bowel malignancies. We explore the value of VCE in the initial workup and management of a series of small bowel carcinoid patients.

Methods: We retrospectively analyzed adult patients undergoing surgical management for small bowel lesions from July 2005 to September 2015 at a tertiary care center. Patient characteristics, presenting symptomatology, diagnostic workup and surgical management were analyzed among patients with histologically confirmed small bowel carcinoid tumors.

Results: Our study identified 16 patients treated surgically for small bowel carcinoids. The majority of patients (87.5%) presented with either occult gastrointestinal bleeding or anemia. Most patients (87.5%) were initially evaluated with various endoscopic and imaging modalities before all ultimately undergoing surgery. Seventy-five percent of patients had a VCE, with 83.3% (10/12) having positive findings that correlated with intraoperative findings compared to 62.5% (5/8) with computed tomography scan, 21.4% (3/14) with colonoscopy, 44% (4/9) with deep enteroscopy, and 0% (0/9) with esophagogastroduodenoscopy (EGD).

Conclusions: In the absence of any contraindications, VCE is an effective endoscopic modality in the diagnostic workup of small bowel NETs. Furthermore, positive VCE findings appear to highly correlate with surgical findings, thus suggesting a valuable role for VCE in the initial surgical assessment of patients with small bowel NETs.

Keywords: Carcinoid; Neuroendocrine tumors; Small bowel; Video capsule endoscopy; Surgical resection

Introduction

Neuroendocrine tumors (NETs) - formerly known as carcinoids - arise at many sites throughout the body, including, the lungs, gastrointestinal (GI) tract, hepatobiliary system, pancreas, and reproductive organs [1]. The GI tract is the most common site for NETs, accounting for 60% of tumors, with the small bowel comprising 42% of all GI NETs [1, 2]. Diagnosing small bowel NETs remains challenging given their non-specific presentations and low incidence, accounting for approximately 1.4% of all GI malignancies [3]. Despite their low incidence, neoplasms of the small intestine are responsible for 75% of the symptomatic small bowel lesions requiring surgical intervention [4, 5], making their timely detection and accurate localization highly pertinent.

Computed tomography (CT) and magnetic resonance imaging (MRI) are the most commonly used modalities for the initial evaluation of suspected small bowel NETs given their good sensitivity, specificity, and availability [2, 6]. Nevertheless, despite their overall relatively high sensitivities, both CT and MRI have been limited in their usefulness for detecting GI NETs, particularly in the small intestine [2]. In recent years, video capsule endoscopy (VCE) has significantly improved the ability to detect small bowel malignancies with multiple studies demonstrating a clear superiority for VCE in detecting small bowel tumors compared to radiologic imaging [7]. VCE is most commonly indicated in cases of overt or occult obscure GI bleeding (OGIB), which is a common presenting symptom of small bowel malignancies, including NETs [7]. Current literature demonstrates that VCE is more accurate in detecting malignant and benign small bowel masses compared to CT and barium studies [8]. However, current literature does

Manuscript submitted November 20, 2017, accepted December 12, 2017

^aDepartment of Internal Medicine, Duke University Medical Center, Durham, NC, USA

^bDepartment of Surgery, University of Massachusetts Medical School, Worcester, MA, USA

^cDepartment of Internal Medicine, University of Massachusetts Medical School, Worcester, MA, USA

^dDivision of Gastroenterology, University of Massachusetts Medical School, Worcester, MA, USA

^eThese authors contributed equally to this work.

^fCorresponding Author: Michael G. Noujaim, Department of Internal Medicine, Duke University Medical Center, Durham, NC, USA.
Email: mgn9@duke.edu

doi: <https://doi.org/10.14740/gr937w>

Table 1. Patient Characteristics

	All patients (n = 16)
Age (mean, years)	64 ± 12.5
Male (%)	7 (44)
Race (%)	
Caucasian	16 (100)
Co-morbidities	
Body mass index (kg/m ²)	28.2 ± 10.3
Tobacco use	6 (37.5)
History of cancer	3 (19)
Presentation	
Acute	1 (6.25)
Chronic	14 (87.5)
Acute-on-chronic	1 (6.25)
Symptoms	
GI bleed	9 (56.2)
Anemia	5 (31.2)
Nausea/vomit	4 (25)
Diarrhea	3 (19)
Abdominal pain	6 (37.5)

Values are N (%) or mean (standard deviation) unless otherwise specified.

not specifically demonstrate the utility of VCE in identifying small bowel carcinoids.

In this study, we retrospectively explore the value and utility of VCE in the initial workup and management of 16 surgically confirmed small bowel NET cases.

Patients and Methods

Patient population

A retrospective chart analysis was performed on adult patients (≥ 18 years of age) who underwent open or laparoscopic abdominal surgery for suspected small bowel lesions in the jejunum or ileum at a tertiary care center from July 2005 to September 2015. Only surgically resected cases with histologically proven NETs were included in the study. Study design and conduct was reviewed and approved by the University of Massachusetts Medical School's institutional review board.

Data collection

Medical charts were reviewed for patient demographic characteristics, co-morbidities, pre-operative imaging/workup, endoscopic interventions, hospital course and disposition. Study data were collected in REDCap (Research Electronic Data Capture) electronic data capture tools hosted at the University

Table 2. Endoscopy and Imaging Findings

	All patients (n = 16)	
	Overall	Positive findings [§]
Endoscopy		
EGD	9 (56)	0 (0)
Colonoscopy	14 (87)	3 (21.4)
Video capsule endoscopy	12 (75)	10 (83.3)
Deep enteroscopy	9 (56)	4 (44)
None	2 (12.5)	-
Radiology		
X-ray	2 (12.5)	0 (0)
CT	8 (50)	5 (62.5)
CTE	4 (25)	3 (75)
MRE	2 (12.5)	1 (50)
None	4 (25)	-

Values are N (%) unless otherwise specified. [§]Positive finding that correlated to operative findings/location.

of Massachusetts Medical School. REDCap is a secure, web-based application designed to support data capture for research studies, providing 1) an intuitive interface for validated data entry; 2) audit trails for tracking data manipulation and export procedures; 3) automated export procedures for seamless data downloads to common statistical packages; and 4) procedures for importing data from external sources [9].

Results

Patient characteristics

Our study identified 16 patients treated surgically for small bowel NETs. The mean age of the study sample was approximately 64 years old, over half were female (56%), and all were Caucasian. The majority of patients (87.5%) presented with chronic symptoms and the most common presenting symptoms were OGIB and anemia (87.5%). Over one-third (37.5%) of patients had abdominal pain associated with obstructive symptoms (diarrhea, nausea, and vomiting) on presentation (Table 1).

Endoscopy and imaging findings

Almost all of the patients (87.5%) were initially evaluated with one or more of the endoscopic and/or imaging modalities listed in Table 2. Notably, three-quarters (75%) were evaluated using VCE. All 16 patients ultimately underwent surgical therapy. When retrospectively compared to the other endoscopic and imaging modalities, VCE not only detected small bowel tumors more often than the other studies, it also was the only modality whose positive findings most highly correlated with intraoperative findings in terms of location, tumor morphology, and

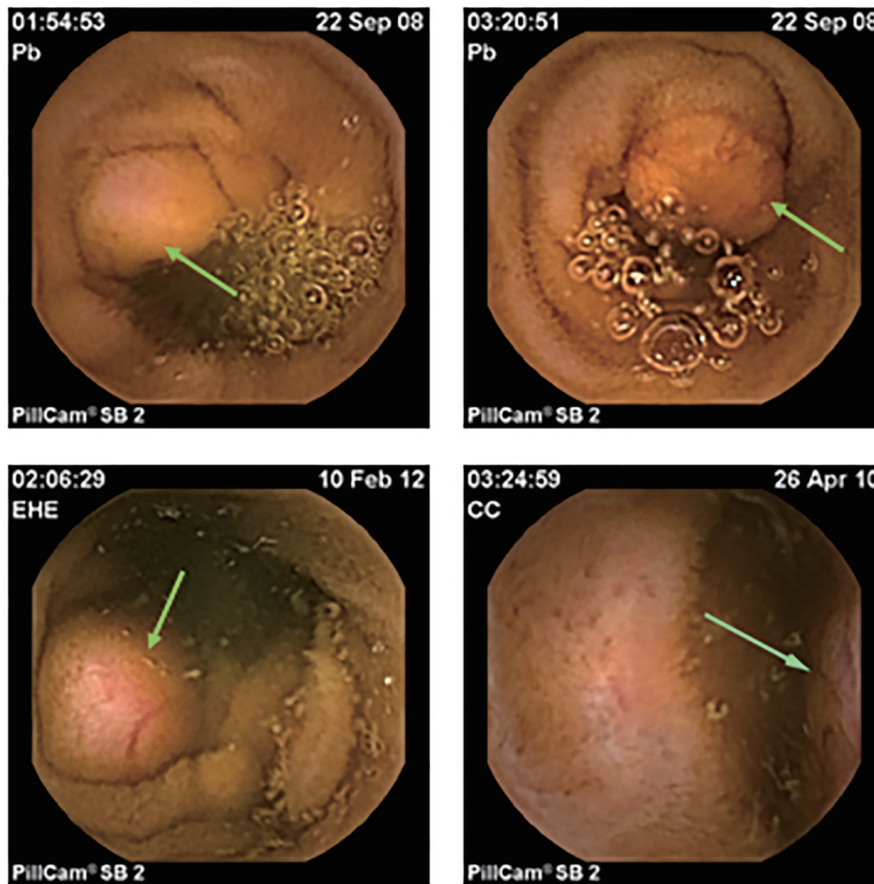

Figure 1. Examples of small bowel neuroendocrine tumors (carcinoids) detected on video capsule endoscopy.

number of lesions (Fig. 1).

Operative details and final histopathology

Over two-thirds (68.7%) of patients underwent a small bowel resection with primary anastomosis, four (25%) had an ileocectomy due to the ileocecal location of their tumor(s) and one patient had a small bowel resection and a cecectomy due to a multifocal lesion. Only five patients had a pre-operative clinical diagnosis of NET; nevertheless, all 16 patients had a final postoperative, histologically proven diagnosis of GI NET (Table 3).

Upon surgical resection, 75% of patients had multiple lesions. Two patients had only a single jejunal mass, 11 patients had only ileal involvement and three patients had both jejunal and ileal lesions. Final histopathologic examination revealed that all specimens invaded at least the submucosa and 75% had either vascular, lymphatic or neural invasion.

Follow-up and survival

There was only one 30-day readmission for wound abscess and *Clostridium difficile* infection. Median follow-up time

was 53.5 months (6 - 98) with over two-thirds (68.7%) of patients being asymptomatic at the time of follow-up. Four patients (25%) had diarrhea and three patients (18.75%) had either obstruction, nausea/vomiting or abdominal pain at

Table 3. NET Characteristics in the Surgical Pathology Report

All patients (n = 16)	
Depth of invasion	
Serosa	6 (37.5)
Muscularis	7 (43.7)
Submucosa	3 (18.7)
Mucosa	0 (0)
Neurovascular invasion	
Vascular	6 (37.5)
Local lymph node(s)	11 (68.7)
Neural	1 (6.25)
No invasion	4 (25)
Final histologic diagnosis	
Carcinoid (NET)	16 (100)

Values are N (%) unless otherwise specified.

Table 4. Follow-Up and Survival

	All patients (n = 16)
30-day readmission	1 (6.25)
30-day mortality	0 (0)
Reoperation	3 (18.7)
Median follow-up in months (range)	53.5 (6 - 98)
Symptoms at follow-up	
Obstructive	1 (6.25)
Diarrhea	4 (25)
Nausea/vomit	1 (6.25)
Abdominal pain	1 (6.25)
None	11 (68.7)
Survival at time of chart review	14 (87.5)
Cause of death	
Metastatic disease	2 (12.5)

Values are N (%) or mean (standard deviation) unless otherwise specified.

follow-up. All 16 patients were alive at 30-day follow-up. At the time of our chart review, only two patients had died due to metastatic disease - notably, both patients initially presented with obstructive symptoms, received no endoscopic interventions, and were found to have multiple lesions upon surgical resection. Nevertheless, both patients were alive, although symptomatic (diarrhea/vomiting) at > 80 months follow-up. In general, even though small and metastatic to local nodes, none of the NETs in this cohort had recurred after surgical resection (Table 4).

Discussion

In this retrospective case series, we demonstrate the usefulness of VCE in the initial workup and detection of small bowel NETs. Over the past decade, VCE has surfaced as a valuable tool in the diagnosis of small bowel lesions, particularly in patients presenting with OGIB and/or with clinical suspicion for small bowel malignancies [8, 10, 11]. By enabling visualization of the full length of the small intestines, VCE allows for a diagnosis and focused treatment. In a recent prospective study comparing wireless capsule endoscopy with intraoperative enteroscopy in patients with OGIB, one study found VCE had a sensitivity, specificity, and positive and negative predictive value of capsule endoscopy were 95%, 75%, 95%, and 86%, respectively [12]. Furthermore, a prospective study involving 28 patients admitted with OGIB compared VCE, CT angiography and standard angiography in detecting a bleeding source. The study found that VCE detected a source of bleeding in 72% of patients, compared to 24% by CT angiography and 56% by standard angiography [13]. In addition, VCE has been shown to have higher diagnostic yields compared to current imaging and endoscopic modalities [8, 10, 11]. For instance, a recent meta-analysis by Triester et al looking at three studies

with a total of 88 patients revealed a yield of 67% for VCE compared to 8% for small bowel radiographic studies [11]. The same analysis found VCE to be superior to both push enteroscopy and small bowel barium imaging for the diagnosis of clinical pathology in patients with OGIB [11]. Another recent retrospective cohort demonstrated that benign and malignant small bowel masses were more frequently identified on VCE compared to barium studies and CT findings [8].

In our present study, 75% (12/16) of patients had a VCE, with 83.3% (10/12) having positive findings that correlated with intraoperative findings compared to 62.5% (5/8) with CT scan, 21.4% (3/14) with colonoscopy, 44% (4/9) with deep enteroscopy, and 0% (0/9) with esophagogastroduodenoscopy (EGD). This is consistent with current literature that demonstrates high diagnostic yield of VCE [8, 10, 11]. As a result, our findings are in line with the growing body of literature highlighting the advantage and utility of VCE compared to other endoscopic and imaging modalities in detecting and diagnosing small bowel pathology. Furthermore, the natural history of small bowel NETs even with local metastases appears different from those presenting with pain, diarrhea and obstruction. Our findings suggest that small bowel NETs may behave differently from NETs arising in other anatomic sites.

Conclusion

In patients for whom there are no contraindications, VCE is an effective, non-invasive, and reliable endoscopic modality in the diagnostic workup of small bowel tumors, including NETs. Furthermore, positive VCE findings appear to highly correlate with surgical findings, thus suggesting a valuable role for VCE in the initial surgical assessment of patients with small bowel NETs.

References

1. Godwin JD, 2nd. Carcinoid tumors. An analysis of 2,837 cases. *Cancer*. 1975;36(2):560-569.
2. ElGuindy YM, Javadi S, Menias CO, Jensen CT, El-samaloty H, Elsayes KM. Imaging of secretory tumors of the gastrointestinal tract. *Abdom Radiol (NY)*. 2017;42(4):1113-1131.
3. Herlinger H, Maglinte DDT, Birnbaum BA, eds. *Clinical imaging of the small intestine*. 2nd ed. New York, NY: Springer-Verlag, 2001; 575.
4. Herbsman H, Wetstein L, Rosen Y, Orces H, Alfonso AE, Iyer SK, Gardner B. Tumors of the small intestine. *Curr Probl Surg*. 1980;17(3):121-182.
5. Barclay TH, Schapira DV. Malignant tumors of the small intestine. *Cancer*. 1983;51(5):878-881.
6. Cloyd JM, Poultsides GA. Non-functional neuroendocrine tumors of the pancreas: Advances in diagnosis and management. *World J Gastroenterol*. 2015;21(32):9512-9525.
7. Hara AK, Leighton JA, Sharma VK, Heigh RI, Fleischer DE. Imaging of small bowel disease: comparison of capsule endoscopy, standard endoscopy, barium examina-

- tion, and CT. *Radiographics*. 2005;25(3):697-711; discussion 711-698.
8. Hara AK, Leighton JA, Sharma VK, Fleischer DE. Small bowel: preliminary comparison of capsule endoscopy with barium study and CT. *Radiology*. 2004;230(1):260-265.
 9. Harris PA, Taylor R, Thielke R, Payne J, Gonzalez N, Conde JG. Research electronic data capture (REDCap)--a metadata-driven methodology and workflow process for providing translational research informatics support. *J Biomed Inform*. 2009;42(2):377-381.
 10. Mishkin DS, Chuttani R, Croffie J, Disario J, Liu J, Shah R, Somogyi L, et al. ASGE Technology Status Evaluation Report: wireless capsule endoscopy. *Gastrointest Endosc*. 2006;63(4):539-545.
 11. Triester SL, Leighton JA, Leontiadis GI, Fleischer DE, Hara AK, Heigh RI, Shiff AD, et al. A meta-analysis of the yield of capsule endoscopy compared to other diagnostic modalities in patients with obscure gastrointestinal bleeding. *Am J Gastroenterol*. 2005;100(11):2407-2418.
 12. Hartmann D, Schmidt H, Bolz G, Schilling D, Kinzel F, Eickhoff A, Huschner W, et al. A prospective two-center study comparing wireless capsule endoscopy with intraoperative enteroscopy in patients with obscure GI bleeding. *Gastrointest Endosc*. 2005;61(7):826-832.
 13. Saperas E, Dot J, Videla S, Alvarez-Castells A, Perez-Lafuente M, Armengol JR, Malagelada JR. Capsule endoscopy versus computed tomographic or standard angiography for the diagnosis of obscure gastrointestinal bleeding. *Am J Gastroenterol*. 2007;102(4):731-737.